

NEURODEGENERATIVE CHANGES INDUCED BY INJECTION OF β -AMYLOID PEPTIDE FRAGMENT (25-35) IN HIPPOCAMPUS ARE ASSOCIATED WITH NGF-SIGNALING ACTIVATION

Stepanichev MYu [✉], Ivanov AD, Lazareva NA, Moiseeva YuV, Gulyaeva NV

Functional Biochemistry of Nervous System Laboratory,
Institute of Higher Nervous Activity and Neurophysiology, Russian Academy of Sciences, Moscow, Russia

β -amyloid peptide ($A\beta$) is an important component of the neurodegeneration mechanism in Alzheimer's disease. This work investigates the effect of intrahippocampal injection of $A\beta(25-35)$ fragment on nerve growth factor (NGF) signalling. Aggregated $A\beta(25-35)$ was injected into rat dorsal hippocampus. Rats in the control group received injections of the peptide with an inverted amino acid sequence and a solvent. It was shown that $A\beta(25-35)$ induces neuron death in rat hippocampus. Neurodegeneration was accompanied by a statistically significant increase ($p < 0.05$) in p75NTR neurotrophin receptor expression in all animals who had received exogenous peptides, and by an increased level of NGF in the hippocampus of those rats who had been injected with $A\beta(25-35)$. The study results demonstrate that changes in the hippocampus induced by $A\beta(25-35)$ are accompanied by increased NGF signalling, which, to some extent, supports the current clinical data obtained from patients with Alzheimer's. The changes mentioned above are compensatory. However, both damage repair and further degenerative processes can be the ultimate outcome.

Keywords: β -amyloid peptide, hippocampus, nerve growth factor, p75NTR receptor, neurodegeneration, Alzheimer's disease

Funding: this study was supported by the Russian Foundation for Basic Research (grants no. 13-04-01019a and 16-04-01054a).

✉ **Correspondence should be addressed:** Mikhail Stepanichev
ul. Butlerova, d. 5A, Moscow, Russia, 117485; mikhail_stepanichev@yahoo.com

Received: 14.02.2016 **Accepted:** 19.02.2016

НЕЙРОДЕГЕНЕРАТИВНЫЕ ИЗМЕНЕНИЯ, ВЫЗВАННЫЕ ВВЕДЕНИЕМ ФРАГМЕНТА (25–35) β -АМИЛОИДНОГО ПЕПТИДА В ГИППОКАМП, СВЯЗАНЫ С АКТИВАЦИЕЙ NGF-СИГНАЛИНГА

М. Ю. Степаничев [✉], А. Д. Иванов, Н. А. Лазарева, Ю. В. Моисеева, Н. В. Гуляева

Лаборатория функциональной биохимии нервной системы,
Институт высшей нервной деятельности и нейрофизиологии РАН, Москва

В механизме нейродегенерации при болезни Альцгеймера важную роль играет β -амилоидный пептид ($A\beta$). В работе исследовали влияние интрагиппокампальной инъекции фрагмента $A\beta(25-35)$ на систему сигналинга фактора роста нервов (NGF). Крысам вводили агрегированный $A\beta(25-35)$ в область дорзального гиппокампа. Контрольной группе проводили инъекции пептида с обратной аминокислотной последовательностью и растворителя. Показано, что $A\beta(25-35)$ вызывал гибель нейронов в гиппокампе крыс. Нейродегенеративные процессы сопровождалась достоверным ($p < 0,05$) увеличением экспрессии рецептора нейротрофинов p75NTR у всех животных, получавших экзогенные пептиды, и повышением уровня NGF в гиппокампе только тех крыс, которым делали инъекцию $A\beta(25-35)$. Результаты исследования демонстрируют, что вызванные $A\beta(25-35)$ изменения в гиппокампе сопровождаются усилением NGF-сигналинга. Данное усиление в определенной степени подтверждает имеющиеся данные клинических наблюдений у пациентов с болезнью Альцгеймера. Указанные изменения носят компенсаторный характер, однако конечным результатом может быть как репарация повреждения, так и дальнейшее усиление дегенеративного процесса.

Ключевые слова: β -амилоидный пептид, гиппокамп, фактор роста нервов, рецептор p75NTR, нейродегенерация, болезнь Альцгеймера

Финансирование: работа выполнена при поддержке Российского фонда фундаментальных исследований (гранты № 13-04-01019a и 16-04-01054a).

✉ **Для корреспонденции:** Михаил Юрьевич Степаничев
117485, г. Москва, ул. Бултерова, д. 5А; mikhail_stepanichev@yahoo.com

Статья поступила: 14.02.2016 **Статья принята к печати:** 19.02.2016

One of the key components of Alzheimer's disease pathogenesis is a β -amyloid peptide ($A\beta$). It consists of 40 to 42 amino acids and is an intramembrane fragment of a large transmembrane protein precursor. $A\beta$ is a product of its precursor proteolytic processing in the amyloidogenic pathway. Though the ultimate role of $A\beta$ is still unclear, its accumulation in patient's brain in the

form of soluble aggregates and insoluble deposits is the most important marker of Alzheimer's disease. Because $A\beta$ exhibits toxicity to neurons, intracerebral injections of this peptide in animals can help to model some aspects of a complicated pattern of Alzheimer's disease. Toxicity is characteristic of both a full-length $A\beta$ peptide and some of its shortened fragments,

in particular A β (25–35) undecapeptide that is often seen as a functional domain of A β and is responsible for its aggregating properties [1, 2].

A β (25–35) neurotoxicity following its injection into the hippocampus was demonstrated by D. R. Rush et al [3]. A β (25–35) injection induced the adjacent tissue loss and neuronal degeneration [3]. However, other authors [4] found no neurotoxic effect of A β (25–35) following its administration into the ventral pallidum and substantia innominata. They observed the formation of cavities containing protein aggregates that were positively stained with congo red. Aggregated A β (25–35) caused more conspicuous damage of the CA1 pyramidal layer in the hippocampus compared to the peptide synthesized from the same amino acids in the reversed sequence, A β (35–25) [5–8]. Degenerating neurons were also detected in the temporal cortex following the A β (25–35) injection into the nucleus basalis magnocellularis of rats [9]. It is important to note that undecapeptide injection into some brain structures can induce transsynaptic cytoskeletal damage and astroglial activation that are observed in the actual injection area and also spread to more distant brain areas. Such changes were detected in the hippocampus following the A β (25–35) injection into the amygdala [10]. Our previous work showed that A β (25–35) also induced the activation of astrocytes and microglia in the hippocampus after being injected into this structure [8].

Neuroglial activation in the lesion is a controversial phenomenon. On the one hand, being the actual components of neuroinflammation, activated astrocytes and microglia contribute to the degeneration. When triggered, the mechanisms of neuroinflammation can lead to the dysfunction and death of neurons, which exacerbates further inflammation. Thus, the vicious circle is established in which neuroinflammation causes neurodegeneration [11]. On the other hand, glial activation is a distinct compensatory tissue response, with microglia actively phagocytosing a pathogen that caused tissue damage, e.g., injected A β or amyloid plaque components, and astrocytes contributing to a better supply of neurons with substances necessary for their repair, such as neurotrophins.

One of the most important neurotrophins of the mammalian brain is a nerve growth factor (NGF). NGF is the main neurotrophin that ensures support and functioning of cholinergic neurons in the brain of adult mammals [12, 13]. It is synthesized and released into the extracellular medium by hippocampal and neocortical cells, targets for cholinergic neurons of basal nuclei. In turn, cholinergic neurons in the brain of young, adult and senescing animals express a high affinity NGF receptor (TrkA) and a low affinity NGF receptor (p75NTR) [14], which demonstrates the dependence of the metabolism of those cells on the levels of neurotrophins in both the developing and the mature brain. A signal cascade triggered by NGF becomes particularly important in Alzheimer's development. On early stages of the disease (mild cognitive decline) NGF levels are reduced [15], while later stages (severe dementia) are associated with their increase [15, 16]. Considering a specific role of A β at different stages of the disease, it is likely to be involved in NGF metabolism regulation in Alzheimer's.

The aim of this work was to study the changes in NGF signaling system in the hippocampus of rats following the administration of aggregated A β (25–35).

METHODS

Experiments on animals were conducted in compliance with the Directive of the European Parliament and of European

Council, dated September 22, 2010, and the Order № 267 of the Ministry of Healthcare of the Russian Federation, dated June 19, 2003, on the protection of animals used for scientific experiments. The protocol of the experiment was approved by the Ethics Committee of the Institute of Higher Nervous Activity and Neurophysiology, RAS.

The study was carried out in male Wistar rats from Stolbovaya breeding nursery of the Medical Center for Biomedical Technologies, FMBA (Moscow oblast, Russia), with weights ranging from 290 to 350 g. The rats were kept in plastic cells in fives under vivarium housing conditions with 12h artificial lighting (8:00 — 20:00) and free access to water and food.

The rats were anaesthetized by an intraperitoneal injection of chloral hydrate (350 mg/kg). Aqueous solutions of A β (25–35), a control peptide synthesized from the same amino acids in the reversed sequence A β (35–25), and a vehicle (sterile water) were administered bilaterally in the hippocampus at AP –3.8 mm; L \pm 2.0 mm; DV +3.8 mm from bregma using Model 900 stereotaxic instrument (David Kopf Instruments, USA) [17]. The rats were injected with 3 nmol aggregated A β (25–35) or A β (35–25) (Bachem, Switzerland) in a total volume of 2 μ L (1.5 nmol/ μ L), the control group received the equal volume of sterile water. Injections were performed at a rate of 1 μ L/min. The needle was left in the injection site for 5 minutes for proper substance distribution and for preventing its leakage. Peptide aggregation was performed as described in [18].

7 days after the surgery the rats were decapitated, their brains removed and washed in ice-cold 0.9 % NaCl solution; hippocampus and cerebral cortex were isolated on ice. Those brain structures were frozen and stored at –85 °C for analysis. To measure the NGF level, the tissue was homogenized at the ratio of 1:10 (mass/volume) in a buffer consisting of 100 mM Tris-HCL (pH 7.0), 2 % bovine serum albumin, 1 M NaCl, 4 mM Na₂EDTA, 2 % Triton X-100, 0.1 % NaN₃ and protease inhibitors, namely, 157 μ g/mL benzamidine, 0.1 μ g/mL pepstatin A and 17 μ g/mL PMSF.

The total amount of NGF was measured using ChemiKine Nerve Growth Factor Sandwich ELISA Kit, a reagents kit for the enzyme-linked immunosorbent assay (Merck Millipore, USA), according to the manufacturer's guide. Measurements were performed using Wallac VICTOR 1420 multitasking reader (PerkinElmer, Finland). Protein concentration in the tissue was measured using Coomassie Brilliant Blue G-250 dye. The NGF content was presented in pg/mg protein.

For the histological and enzyme immunoassay, the rats were re-anaesthetized with chloral hydrate (450 mg/kg). Then the brains were fixed by intracardiac perfusion of 4 % paraformaldehyde solution in 0.1 M phosphate buffer (pH 7.4) and stored in the same fixative for 24 hours. 50 μ m thick frontal sections were prepared using VT1200 S vibrating microtome (Leica Biosystems, Germany) and stored at –20 °C in a cryoprotectant. The sections were Nissl-stained with cresyl violet (Merck, Germany). The expression of p75NTR receptor was evaluated on free-floating sections by immunohistological assay using polyclonal rabbit antibodies (Sigma-Aldrich, USA) and diluted 1:100. Antibody binding was detected using goat-anti-rabbit IgG conjugated with biotin (Sigma-Aldrich, USA) diluted 1: 800, and VECTASTAIN Elite ABC Kit (Vector Laboratories, USA), an avidin-biotin complex with horseradish peroxidase. Diaminobenzidine (SIGMA Fast kit; Sigma-Aldrich, USA) was used as a chromogen.

A quantitative evaluation of damage degree was performed using the images of Nissl-stained sections taken with Camedia C-4000 (Olympus, Japan). The length of lesions in the dentate gyrus and CA1 hippocampal field was measured using Image-J

(NIH, USA) software. Based on the length and thickness of the sections, the total CA1 damaged area was measured as described in our earlier work [19]. Evaluation of p75NTR expression was based on the total area exhibiting positive staining in three sections with the most severe hippocampal damage located 500 μm from each other. To estimate the level of expression in an individual animal, the results were averaged and presented in pixels (pxl).

Reagents by Sigma-Aldrich (USA) were used in the study if not specified otherwise

Data were presented as a group arithmetic mean (M) and a standard error mean (SEM). The impact of peptides on the lesion size was evaluated by Kruskal–Wallis test. Differences between the groups were calculated using Mann–Whitney test.

RESULTS

The study of structural changes was carried out in animals ($n = 5$) that received 3 nmol aggregated $\text{A}\beta(25-35)$ injection in the dorsal hippocampus of the left hemisphere 7 days after the peptide had been administered. 3 nmol $\text{A}\beta(35-25)$ were injected in the dorsal hippocampus of the right hemisphere of the same animals. To assess the effect of the vehicle, the controls ($n = 5$) were injected with the equal volume of sterile water in the hippocampus of the left hemisphere and sterile 0.9% NaCl solution into the hippocampus of the right hemisphere. The majority of neurons in the assayed brain sections of the controls had normal morphology. Chromatophilic neurons in neocortex and primary olfactory cortex were rarely observed. Injections of isotonic solution did not induce a considerable damage in rat hippocampus. Small lesions associated with the needle penetration were found in the vicinity of the injection site after the vehicle had been introduced to the CA1 hippocampal field. Single chromatophilic cells were found in the CA3 field. At the same time, distinct structural changes of dentate gyrus (DG) were observed. In the first place, those changes were reflected in the considerable cell death of the DG upper blade. It should be mentioned that lesions were most conspicuous in the injection area and decreased in size further from the injection site. On the whole, these data correlate with the results of our previous works [8, 20].

Intrahippocampal administration of non-toxic $\text{A}\beta(35-25)$ resulted in the conspicuous cavitation in the studied brain area. Along with it, a substantial damage of the DG upper and sometimes lower blades was observed. The degree of CA1 hippocampal field damage was comparable to the one in the brains of the controls who had received sterile water. In contrast to $\text{A}\beta(35-25)$, administration of toxic aggregated peptide $\text{A}\beta(25-35)$ induced a more statistically significant ($p < 0.05$) damage in the CA1 field (Fig. 1). Variance analysis showed the dependence of the CA1 field lesion size on $\text{A}\beta(25-35)$ activity [$H(2, 15) = 8.9$; $p < 0.02$]. The CA1 field lesion size was significantly ($p < 0.05$) bigger compared to the hippocampus of the control rats that had been injected with water and to the hemisphere where a non-toxic peptide had been injected. No correlation was observed between the DG lesion size and the peptide administration [$H(2, 15) = 4.0$; $p = 0.1$] (Fig. 2). Thus, a higher sensitivity of CA1 neurons to a toxic effect of $\text{A}\beta(25-35)$ was shown compared to DG neurons.

The development of neurodegenerative processes induced by $\text{A}\beta(25-35)$ administration in the hippocampus is accompanied by significant changes in the system of neurotrophin supply. Thus, in the hippocampus of rats a statistically significant ($p < 0.05$) change in the expression of

p75NTR receptor was observed. A statistically significant expansion of the area stained with specific antibodies to p75NTR protein was observed after both $\text{A}\beta(35-25)$ and toxic $\text{A}\beta(25-35)$ injections (Fig. 3). No specific effect of $\text{A}\beta(25-35)$ on this value was detected. Peptide injections in the hippocampus resulted in the increased levels of NGF in this brain region (Fig. 4). At the same time, the injection of toxic $\text{A}\beta(25-35)$ produced a more prominent effect on NGF levels compared to $\text{A}\beta(35-25)$.

DISCUSSION

This work has demonstrated that $\text{A}\beta(25-35)$ injection in the hippocampus leads to neurodegeneration that is most conspicuously expressed in the pyramidal layer of CA1 field cells. Cell damage and death were localized mainly in the injection area; the lesion size in the pyramidal layer was significantly bigger in the rats that had received the injection of $\text{A}\beta(25-35)$, in contrast to the injections of the control peptide with a reversed amino acid sequence or the vehicle (sterile water). We should note that DG damage was observed in the hippocampus of animals in all groups except for those that had been injected with sterile isotonic NaCl solution. The damage of this structure is likely to have been caused by the syringe point being at the edge of the dentate gyrus lateral blade in accordance with the stereotaxic atlas coordinates, and granule cells were subjected to osmotic shock.

Neurodegenerative processes were accompanied by the increased p75NTR neurotrophin receptor expression that was observed in the hippocampus of the rats that had been administered to both $\text{A}\beta(25-35)$ and $\text{A}\beta(35-25)$. The functions of this receptor in the brain are diverse [21]. It can contribute to the survival of damaged neurons by enhancing the effective functioning of Trk receptors; it can also induce apoptosis of

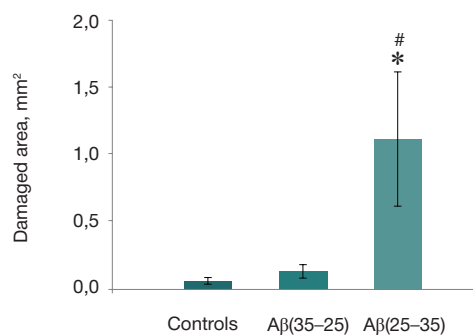

Fig. 1. Effect of amyloid peptide injection on the lesion size in CA1 hippocampal field of rats. * — $p < 0.05$ compared to the controls (vehicle injection), # — $p < 0.05$ compared to the group injected with $\text{A}\beta(35-25)$; Mann–Whitney test

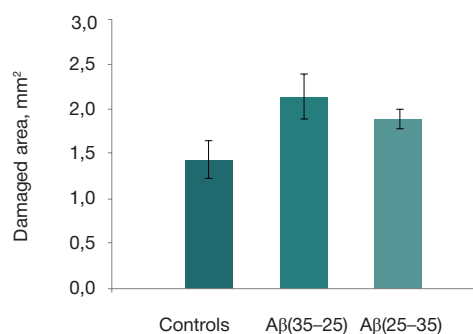

Fig. 2. Effect of amyloid peptide injection on the lesion size in dentate gyrus of rats

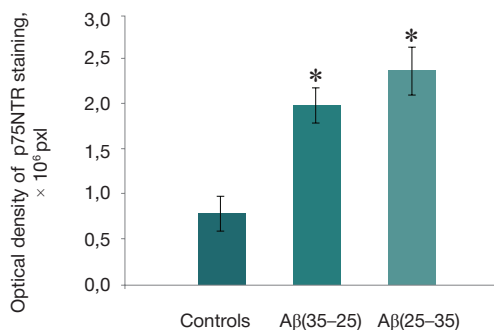

Fig. 3. Effect of amyloid peptide injection on p75NTR receptor expression in the hippocampus of rats

* — $p < 0.05$ compared to the controls (vehicle injection); Mann-Whitney test.

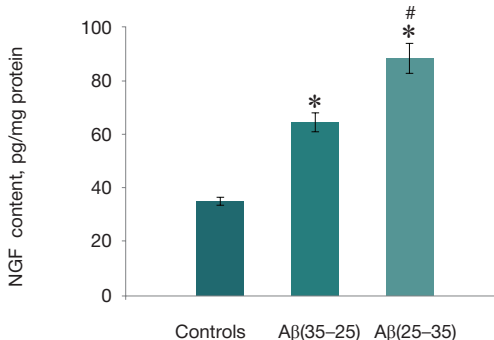

Fig. 4. Effect of amyloid peptide injection on the amount of NGF in the hippocampus of rats

* — $p < 0.05$ compared to the controls (vehicle injection),

— $p < 0.05$ compared to the group injected with A β (35-25); Mann-Whitney test.

damaged cells to reduce the inflammatory response, maintain the microenvironment for regeneration purposes, and control neuroinflammation. It is known that the expression of this receptor increases considerably in the hippocampus of patients with Alzheimer's, where A β can interact with p75NTR, contributing to cell death [22]. It was shown that in SH-SY5Y neuroblastoma cell culture A β (25-35) can bind to this receptor just as the full length peptide A β (1-42) [23]. At the same time, a peptide with a reversed amino acid sequence A β (42-1) did not display such properties. It should be noted that the mechanisms that help A β trigger the expression of p75NTR have not been fully understood. Moreover, it is a common belief that in the hippocampus p75NTR is expressed only on the afferent endings of basal nuclei cholinergic neurons [22].

References

1. Kaminsky YG, Marlatt MW, Smith MA, Kosenko EA. Subcellular and metabolic examination of amyloid-beta peptides in Alzheimer disease pathogenesis: evidence for Abeta(25-35). *Exp Neurol.* 2010 Jan; 221 (1): 26-37.
2. Gulyaeva NV, Stepanichev MYu. Abeta(25-35) as proxyholder for amyloidogenic peptides: in vivo evidence. *Exp Neurol.* 2010 Mar; 222 (1): 6-9.
3. Rush DK, Aschmies S, Merriman MC. Intracerebral β -amyloid(25-35) produces tissue damage: is it neurotoxic? *Neurobiol Aging.* 1992 Sep-Oct; 13 (5): 591-4.
4. Sigurdsson EM, Hejna MJ, Lee JM, Lorens SA. beta-Amyloid 25-35 and/or quinolinic acid injections into the basal forebrain of young male Fischer-344 rats: behavioral, neurochemical and histological

Some authors indicate that p75NTR can be present in the membranes of subgranular zone neuroblasts [24] and in the dendritic spines and afferent terminals of CA1 pyramidal cells [25]. Besides, hippocampal astrocytes can actively express p75NTR, for example, in response to NMDA-receptor antagonists [26]. Microglial cells also express this receptor [27]. Administration of exogenous peptides into the hippocampus of rats similar to the one described in this work led to the significant activation of astrocytes and microglia [8, 19]. No significant difference in p75NTR levels can be explained by the increased expression of astrocytes and microglial cells in response to A β (25-35) and A β (35-25) injections.

After A β (25-35) injections the accumulation of NGF in the hippocampus was more conspicuous than after the injection of a peptide with a reversed amino acid sequence. Alzheimer's pathogenesis is associated with the fluctuations in NGF synthesis. Later disease stages, at which patients are diagnosed with dementia and neurodegeneration, are characterized by the increased NGF levels in brain structures [15, 16]. In contrast to earlier ontogenesis stages, the accumulation of NGF in the brain in pathology can be a controversial phenomenon. On the one hand, NGF is the main neurotrophin that ensures the survival of cholinergic neurons of basal nuclei due to the interaction of its mature form with TrkA and p75NTR receptors [28]. On the other hand, the binding of NGF pro-form to p75NTR receptor can trigger neuronal death [29]. The enzyme immunoassay used in this work for assessing the levels of NGF in tissue did not allow us to separately estimate the levels of NGF pro-form and mature form. Considering the works of other researchers, we can hypothesize that after interaction with A β (25-35), NGF pro-form will be a prevailing NGF molecule in the hippocampus [30]. Thus, it is possible that more intense interaction of NGF pro-form with a large number of p75NTR receptors will contribute to further neuronal death in the hippocampus and the lesion expansion.

CONCLUSIONS

The data obtained in this study show that aggregated A β (25-35) administration into the hippocampus of rats leads to neuronal degeneration in the CA1 field accompanied by the increased levels of NGF. The expression of p75NTR receptor increases in all animals that received A β (25-35) or A β (35-25) exogenous peptides. We hypothesize that A β (25-35) induces NGF signaling activation that contributes to the lesion expansion in the pyramidal cell layer of the hippocampus. Further research is necessary to clarify the molecular mechanisms of the developing neurodegeneration.

- effects. *Behav Brain Res.* 1995 Dec 14; 72 (1-2): 141-56.
5. Stepanichev MYu, Onufriev MV, Moiseeva YuV, Yakovlev AA, Lazareva NA, Gulyaeva NV. Vliyaniye faktora nekroza opukhholi- al'fa i beta-amiloidnogo peptida (25-35) na pokazateli svobodno- radikal'nogo okisleniya i aktivnost' kaspazy-3 v mozge krysa. *Neirokimiya.* 2006; 23 (3): 217-22. Russian.
6. Arias C, Montiel T, Quiroz-Báez R, Massieu L. β -Amyloid neurotoxicity is exacerbated during glycolysis inhibition and mitochondrial impairment in the rat hippocampus in vivo and in isolated nerve terminals: implications for Alzheimer's disease. *Exp Neurol.* 2002 Jul; 176 (1): 163-74.
7. Montiel T, Quiroz-Baez R, Massieu L, Arias C. Role of oxidative stress on β -amyloid neurotoxicity elicited during impairment of

- energy metabolism in the hippocampus: protection by antioxidants. *Exp Neurol*. 2006 Aug; 200 (2): 496–508.
8. Stepanichev MYu, Zdobnova IM, Yakovlev AA, Onufriev MV, Lazareva NA, Zarubenko II, et al. Effects of tumor necrosis factor-alpha central administration on hippocampal damage in rat induced by amyloid beta-peptide (25–35). *J Neurosci Res*. 2003 Jan 1; 71 (1): 110–20.
 9. Manukhina EB, Pshennikova MG, Goryacheva AV, Khomenko IP, Mashina SI, Pokidyshev DA, et al. Role of nitric oxide in prevention of cognitive disorders in neurodegenerative brain injuries in rats. *Bull Exp Biol Med*. 2008 Oct; 146 (4): 391–5.
 10. Sigurdsson EM, Lorens SA, Hejna MJ, Dong XW, Lee JM. Local and distant histopathological effects of unilateral amyloid-beta 25–35 injections into the amygdala of young F344 rats. *Neurobiol Aging*. 1996 Nov–Dec; 17 (6): 893–901.
 11. Steardo L Jr, Bronzuoli MR, Iacomino A, Esposito G, Steardo L, Scuderi C. Does neuroinflammation turn on the flame in Alzheimer's disease? Focus on astrocytes. *Front Neurosci*. 2015 Jul 29; 9: 259.
 12. Niewiadomska G, Mietelska-Porowska A, Mazurkiewicz M. The cholinergic system, nerve growth factor and the cytoskeleton. *Behav Brain Res*. 2011 Aug 10; 221 (2): 515–26.
 13. Mesulam M. Cholinergic aspects of aging and Alzheimer's disease. *Biol Psychiatry*. 2012 May 1; 71 (9): 760–1.
 14. Zhou Y, Lu TJ, Xiong ZQ. NGF-dependent retrograde signaling: survival versus death. *Cell Res*. 2009 May; 19 (5): 525–6.
 15. Schaub RT, Anders D, Golz G, Göhringer K, Hellweg R. Serum nerve growth factor concentration and its role in the preclinical stage of dementia. *Am J Psychiatry*. 2002 Jul; 159 (7): 1227–9.
 16. Counts SE, He B, Prout JG, Michalski B, Farotti L, Fahnestock M, et al. Cerebrospinal fluid proNGF: A putative biomarker for early Alzheimer's disease. *Curr Alzheimer Res*. Epub 2016 Jan 28. PubMed PMID: 26825093.
 17. Paxinos G, Watson C. The rat brain in stereotaxic coordinates. Sydney: Academic Press; 1982.
 18. Maurice T, Lockhart BP, Privat A. Amnesia induced in mice by centrally administered beta-amyloid peptides involves cholinergic dysfunction. *Brain Res*. 1996 Jan 15; 706 (2): 181–93.
 19. Stepanichev MYu, Flegontova OV, Lazareva NA, Egorova LK, Gulyaeva NV. Vliyaniye protivovospalitel'nogo tsitokina interleikina-4 na neurodegeneratsiyu u krys, vyzvannuyu beta-amiloidnym peptidom. *Neirokhimiya*. 2006; 23 (1): 67–72. Russian.
 20. Miguel-Hidalgo JJ, Cacabelos R. Beta-amyloid(1–40)-induced neurodegeneration in the rat hippocampal neurons of the CA1 subfield. *Acta Neuropathol*. 1998 May; 95 (5): 455–65.
 21. Meeker RB, Williams KS. The p75 neurotrophin receptor: at the crossroad of neural repair and death. *Neural Regen Res*. 2015 May; 10 (5): 721–5.
 22. Armato U, Chakravarthy B, Pacchiana R, Whitfield JF. Alzheimer's disease: an update of the roles of receptors, astrocytes and primary cilia (review). *Int J Mol Med*. 2013 Jan; 31 (1): 3–10.
 23. Chakravarthy B, Gaudet C, Ménard M, Atkinson T, Brown L, Laferla FM, et al. Amyloid-beta peptides stimulate the expression of the p75(NTR) neurotrophin receptor in SHSY5Y human neuroblastoma cells and AD transgenic mice. *J Alzheimers Dis*. 2010; 19 (3): 915–25.
 24. Woo NH, Teng HK, Siao CJ, Chiaruttini C, Pang PT, Milner TA, et al. Activation of p75NTR by proBDNF facilitates hippocampal long-term depression. *Nat Neurosci*. 2005 Aug; 8 (8): 1069–77.
 25. Bernabeu RO, Longo FM. The p75 neurotrophin receptor is expressed by adult mouse dentate progenitor cells and regulates neuronal and non-neuronal cell genesis. *BMC Neurosci*. 2010 Oct 20; 11: 136.
 26. Yu W, Zhu H, Wang Y, Li G, Wang L, Li H. Reactive transformation and increased BDNF signaling by hippocampal astrocytes in response to MK-801. *PLoS One*. 2015 Dec 23; 10 (12): e0145651.
 27. Wong I, Liao H, Bai X, Zaknic A, Zhong J, Guan Y, et al. ProBDNF inhibits infiltration of ED1+ macrophages after spinal cord injury. *Brain Behav Immun*. 2010 May; 24 (4): 585–97.
 28. Niewiadomska G, Komorowski S, Baksalerska-Pazera M. Amelioration of cholinergic neurons dysfunction in aged rats depends on the continuous supply of NGF. *Neurobiol Aging*. 2002 Jul–Aug; 23 (4): 601–13.
 29. Ichim G, Tauszig-Delamasure S, Mehlen P. Neurotrophins and cell death. *Exp Cell Res*. 2012 Jul 1; 318 (11): 1221–8.
 30. Iulita MF, Cuello AC. Nerve growth factor metabolic dysfunction in Alzheimer's disease and Down syndrome. *Trends Pharmacol Sci*. 2014 Jul; 35 (7): 338–48.

Литература

1. Kaminsky YG, Marlatt MW, Smith MA, Kosenko EA. Subcellular and metabolic examination of amyloid-beta peptides in Alzheimer disease pathogenesis: evidence for Abeta(25–35). *Exp Neurol*. 2010 Jan; 221 (1): 26–37.
2. Gulyaeva NV, Stepanichev MYu. Abeta(25–35) as proxyholder for amyloidogenic peptides: in vivo evidence. *Exp Neurol*. 2010 Mar; 222 (1): 6–9.
3. Rush DK, Aschmies S, Merriman MC. Intracerebral β -amyloid(25–35) produces tissue damage: is it neurotoxic? *Neurobiol Aging*. 1992 Sep–Oct; 13 (5): 591–4.
4. Sigurdsson EM, Hejna MJ, Lee JM, Lorens SA. beta-Amyloid 25–35 and/or quinolinic acid injections into the basal forebrain of young male Fischer-344 rats: behavioral, neurochemical and histological effects. *Behav Brain Res*. 1995 Dec 14; 72 (1–2): 141–56.
5. Степаничев М. Ю., Онуфриев М. В., Моисеева Ю. В., Яковлев А. А., Лазарева Н. А., Гуляева Н. В. Влияние фактора некроза опухоли-альфа и бета-амилоидного пептида (25–35) на показатели свободнорадикального окисления и активность каспазы-3 в мозге крыс. *Нейрохимия*. 2006; 23 (3): 217–22.
6. Arias C, Montiel T, Quiroz-Báez R, Massieu L. β -Amyloid neurotoxicity is exacerbated during glycolysis inhibition and mitochondrial impairment in the rat hippocampus in vivo and in isolated nerve terminals: implications for Alzheimer's disease. *Exp Neurol*. 2002 Jul; 176 (1): 163–74.
7. Montiel T, Quiroz-Baez R, Massieu L, Arias C. Role of oxidative stress on β -amyloid neurotoxicity elicited during impairment of energy metabolism in the hippocampus: protection by antioxidants. *Exp Neurol*. 2006 Aug; 200 (2): 496–508.
8. Stepanichev MYu, Zdobnova IM, Yakovlev AA, Onufriev MV, Lazareva NA, Zarubenko II, et al. Effects of tumor necrosis factor-alpha central administration on hippocampal damage in rat induced by amyloid beta-peptide (25–35). *J Neurosci Res*. 2003 Jan 1; 71 (1): 110–20.
9. Манухина Е. Б., Пшеничкова М. Г., Горячева А. В., Хоменко И. П., Машина С. И., Покидышев Д. А. и др. Роль оксида азота в предупреждении когнитивных нарушений при нейродегенеративном повреждении мозга у крыс. *Биол. экспер. биол. и мед*. 2008; 146 (4): 391–5.
10. Sigurdsson EM, Lorens SA, Hejna MJ, Dong XW, Lee JM. Local and distant histopathological effects of unilateral amyloid-beta 25–35 injections into the amygdala of young F344 rats. *Neurobiol Aging*. 1996 Nov–Dec; 17 (6): 893–901.
11. Steardo L Jr, Bronzuoli MR, Iacomino A, Esposito G, Steardo L, Scuderi C. Does neuroinflammation turn on the flame in Alzheimer's disease? Focus on astrocytes. *Front Neurosci*. 2015 Jul 29; 9: 259.
12. Niewiadomska G, Mietelska-Porowska A, Mazurkiewicz M. The cholinergic system, nerve growth factor and the cytoskeleton. *Behav Brain Res*. 2011 Aug 10; 221 (2): 515–26.
13. Mesulam M. Cholinergic aspects of aging and Alzheimer's disease. *Biol Psychiatry*. 2012 May 1; 71 (9): 760–1.
14. Zhou Y, Lu TJ, Xiong ZQ. NGF-dependent retrograde signaling: survival versus death. *Cell Res*. 2009 May; 19 (5): 525–6.
15. Schaub RT, Anders D, Golz G, Göhringer K, Hellweg R. Serum nerve growth factor concentration and its role in the preclinical stage of dementia. *Am J Psychiatry*. 2002 Jul; 159 (7): 1227–9.
16. Counts SE, He B, Prout JG, Michalski B, Farotti L, Fahnestock M, et al. Cerebrospinal fluid proNGF: A putative biomarker for early Alzheimer's disease. *Curr Alzheimer Res*. Epub 2016 Jan 28. PubMed PMID: 26825093.
17. Paxinos G, Watson C. The rat brain in stereotaxic coordinates.

- Sydney: Academic Press; 1982.
18. Maurice T, Lockhart BP, Privat A. Amnesia induced in mice by centrally administered beta-amyloid peptides involves cholinergic dysfunction. *Brain Res.* 1996 Jan 15; 706 (2): 181–93.
 19. Степаничев М. Ю., Флегонтова О. В., Лазарева Н. А., Егорова Л. К., Гуляева Н. В. Влияние противовоспалительного цитокина интерлейкина-4 на нейродегенерацию у крыс, вызванную бета-амилоидным пептидом. *Нейрохимия.* 2006; 23 (1): 67–72.
 20. Miguel-Hidalgo JJ, Cacabelos R. Beta-amyloid(1–40)-induced neurodegeneration in the rat hippocampal neurons of the CA1 subfield. *Acta Neuropathol.* 1998 May; 95 (5): 455–65.
 21. Meeker RB, Williams KS. The p75 neurotrophin receptor: at the crossroad of neural repair and death. *Neural Regen Res.* 2015 May; 10 (5): 721–5.
 22. Armato U, Chakravarthy B, Pacchiana R, Whitfield JF. Alzheimer's disease: an update of the roles of receptors, astrocytes and primary cilia (review). *Int J Mol Med.* 2013 Jan; 31 (1): 3–10.
 23. Chakravarthy B, Gaudet C, Ménard M, Atkinson T, Brown L, Laferla FM, et al. Amyloid-beta peptides stimulate the expression of the p75(NTR) neurotrophin receptor in SHSY5Y human neuroblastoma cells and AD transgenic mice. *J Alzheimers Dis.* 2010; 19 (3): 915–25.
 24. Woo NH, Teng HK, Siao CJ, Chiaruttini C, Pang PT, Milner TA, et al. Activation of p75NTR by proBDNF facilitates hippocampal long-term depression. *Nat Neurosci.* 2005 Aug; 8 (8): 1069–77.
 25. Bernabeu RO, Longo FM. The p75 neurotrophin receptor is expressed by adult mouse dentate progenitor cells and regulates neuronal and non-neuronal cell genesis. *BMC Neurosci.* 2010 Oct 20; 11: 136.
 26. Yu W, Zhu H, Wang Y, Li G, Wang L, Li H. Reactive transformation and increased BDNF signaling by hippocampal astrocytes in response to MK-801. *PLoS One.* 2015 Dec 23; 10 (12): e0145651.
 27. Wong I, Liao H, Bai X, Zaknic A, Zhong J, Guan Y, et al. ProBDNF inhibits infiltration of ED1+ macrophages after spinal cord injury. *Brain Behav Immun.* 2010 May; 24 (4): 585–97.
 28. Niewiadomska G, Komorowski S, Baksalerska-Pazera M. Amelioration of cholinergic neurons dysfunction in aged rats depends on the continuous supply of NGF. *Neurobiol Aging.* 2002 Jul–Aug; 23 (4): 601–13.
 29. Ichim G, Tauszig-Delamasure S, Mehlen P. Neurotrophins and cell death. *Exp Cell Res.* 2012 Jul 1; 318 (11): 1221–8.
 30. Iulita MF, Cuello AC. Nerve growth factor metabolic dysfunction in Alzheimer's disease and Down syndrome. *Trends Pharmacol Sci.* 2014 Jul; 35 (7): 338–48.